



Figure 1: TA, anomalous testicular Artery, ARA, accessory renal Artery, RV, renal vein, LK: left kidney.



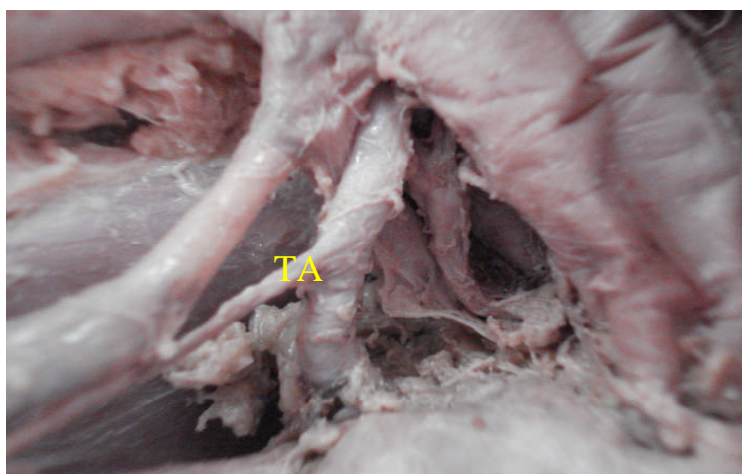

Figure 2: left testicular artery originated from left accessory renal artery, TA

The testicular artery arises at a right angle from the accessory renal artery in mid-distance of its course. (Figure 1).

Left accessory renal artery was found came from anterolateral aspect of abdominal aorta in three cadaver

(figure3).the accessory renal artery originated from abdominal aorta approximately 5 mm inferior to the origin of the main renal artery in two cases and runs toward the lower pole of the kidney